Case series

Distal radius fractures
Surgical treatment with

- external fixators
 - K/W
- bone grafts

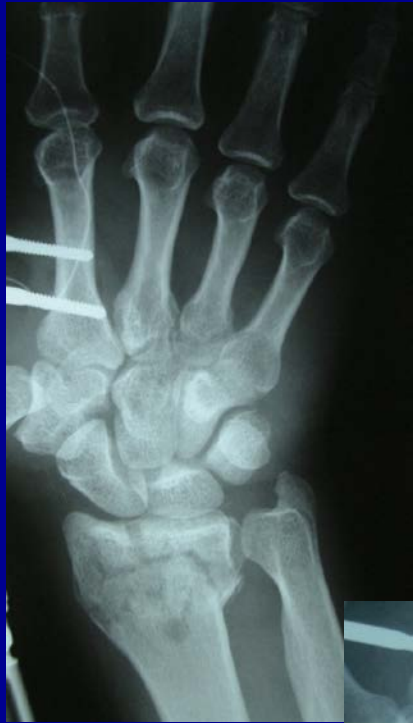

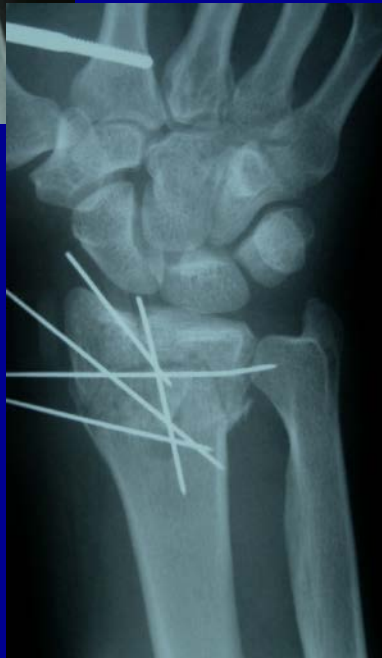

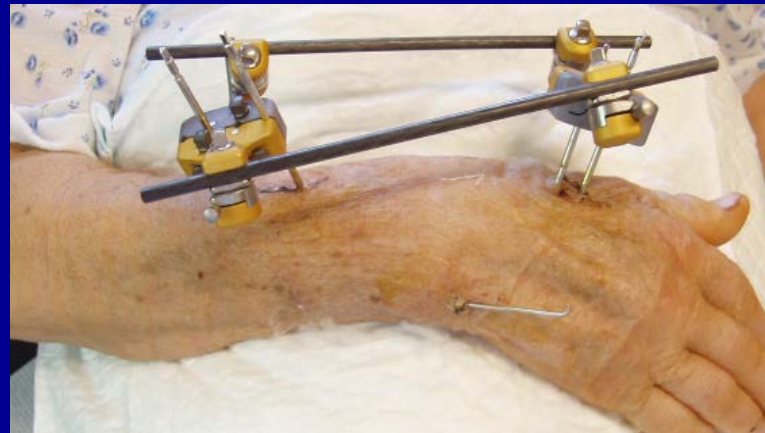

Case 1

Female pt-54 ys old



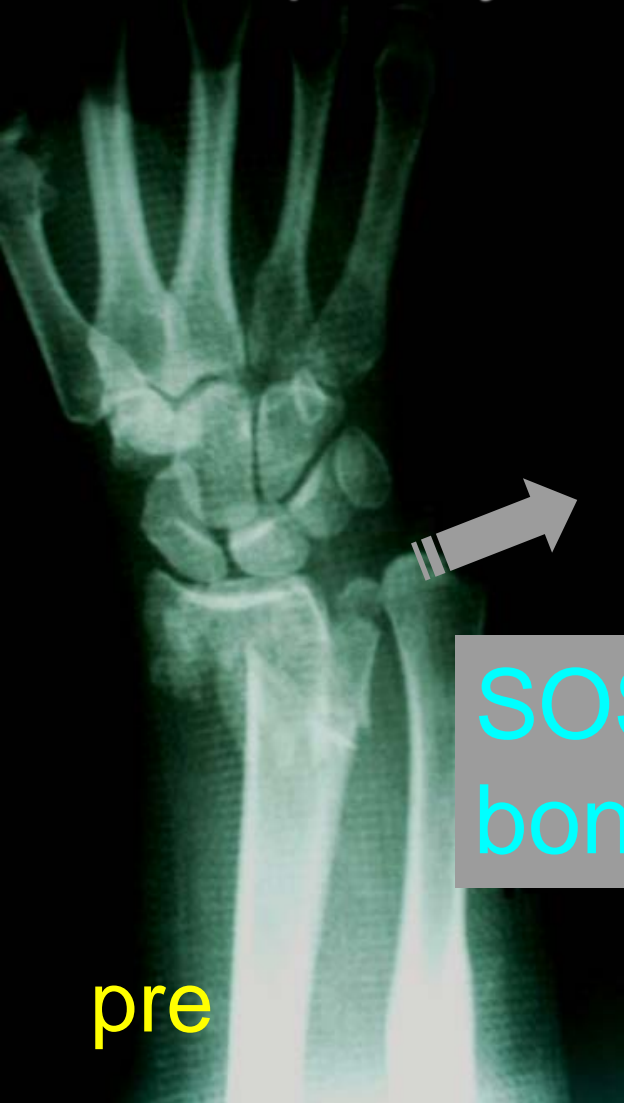

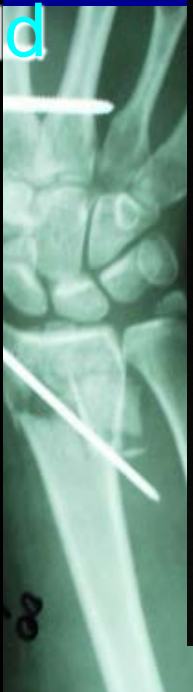

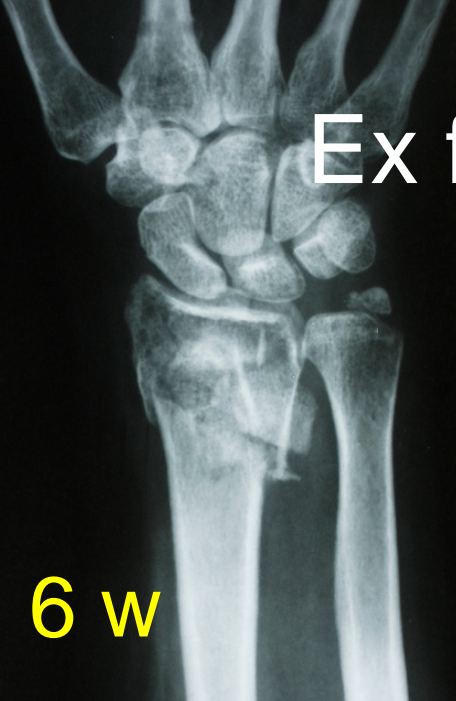

SOS:
bone graft



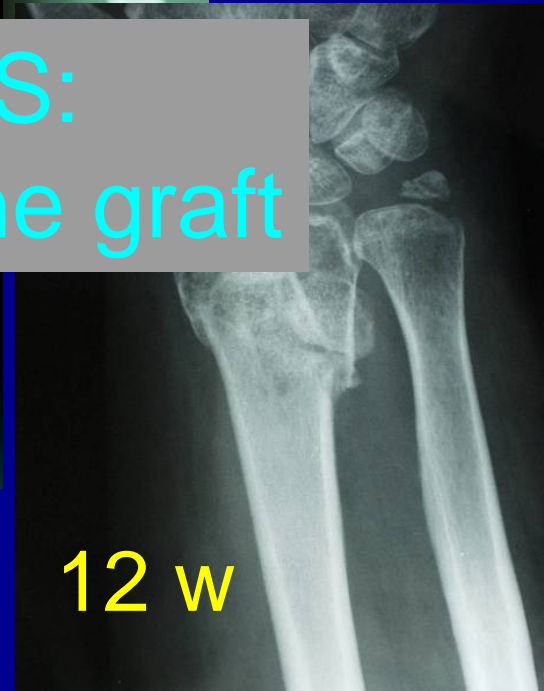

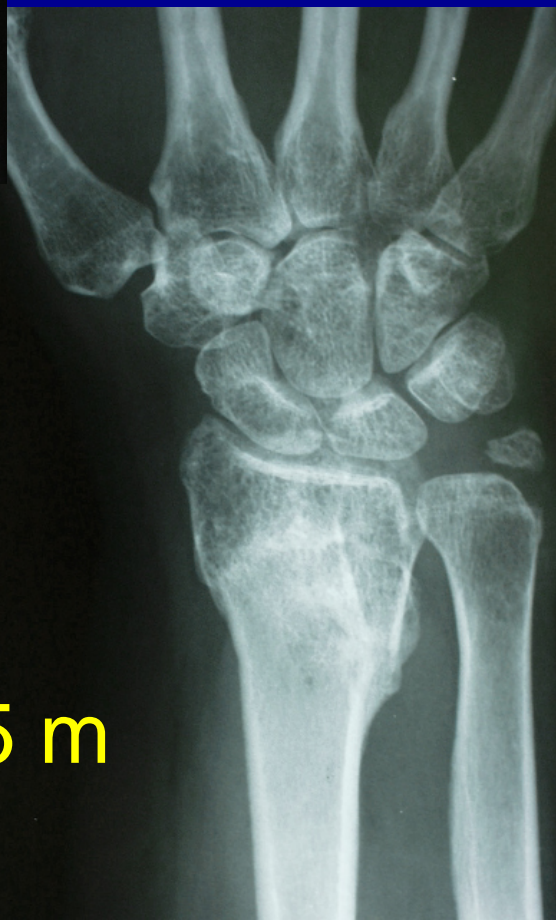

Case 2

Male pt-24 ys old



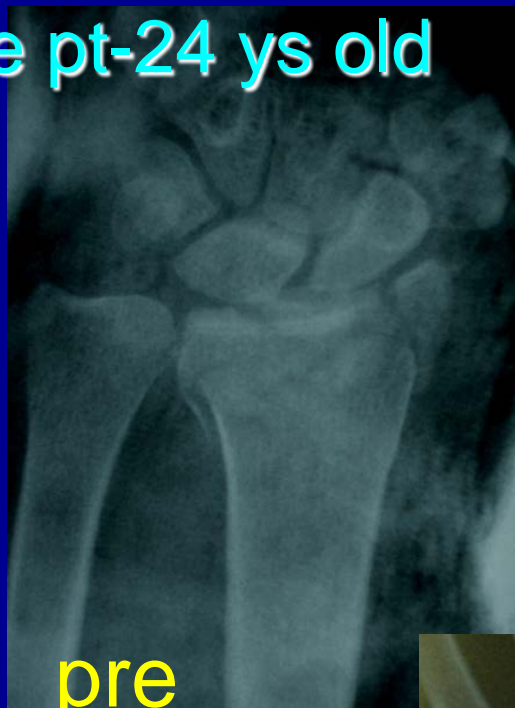

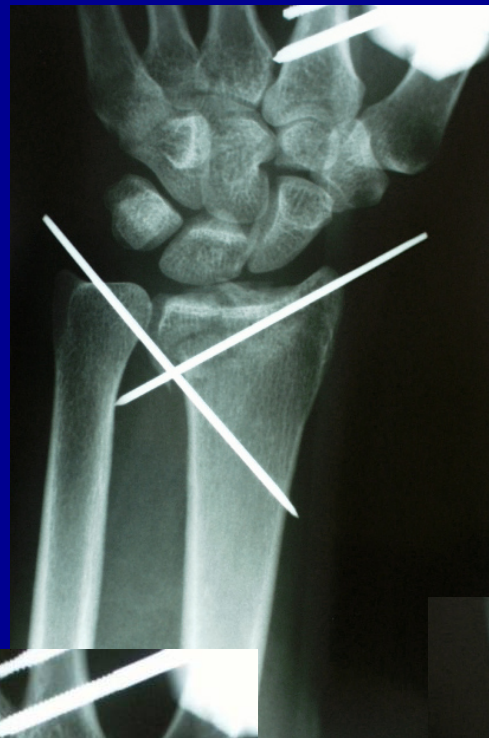

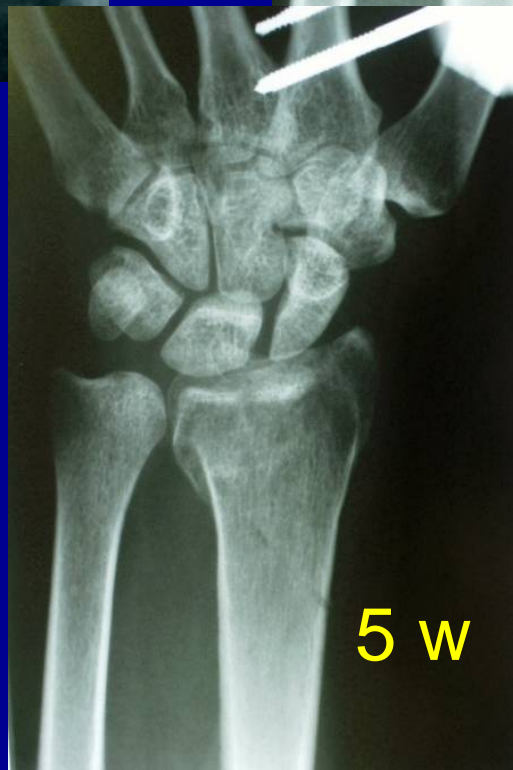

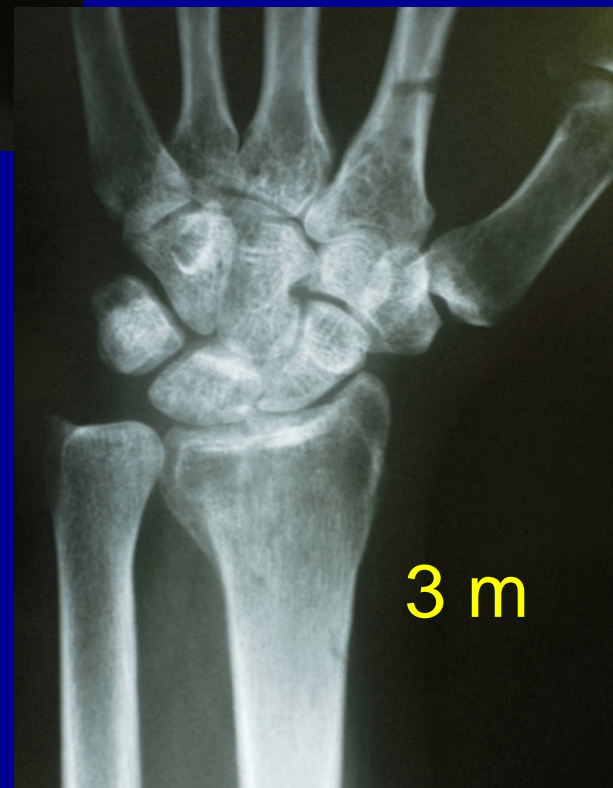

Case 3

Female pt-50 ys old

Ex fix + K/W + BG

pre



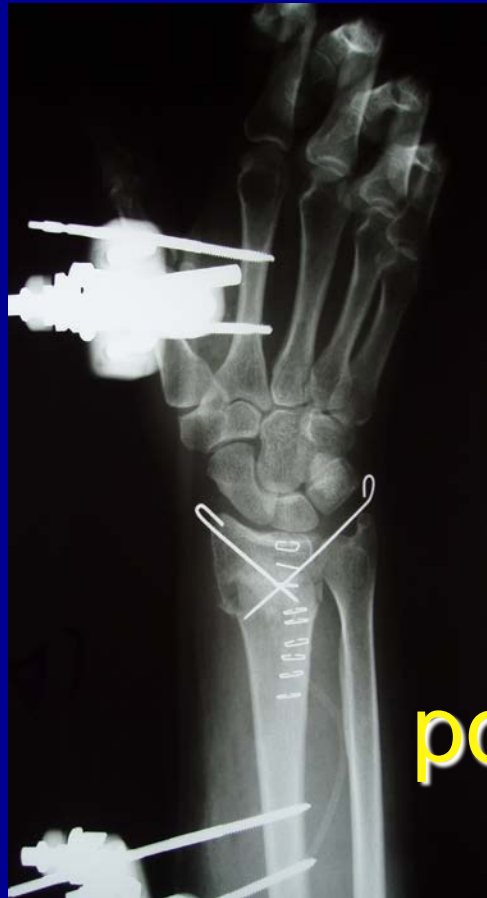

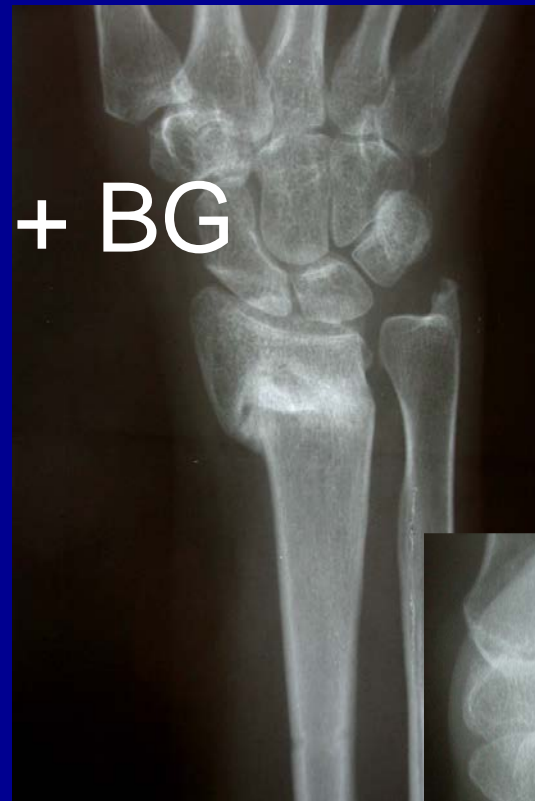

5 m

post-op



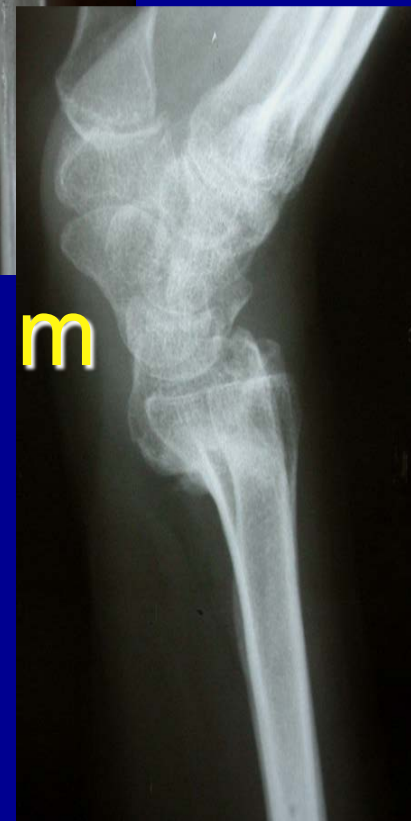

Female pt-50 ys old

Ex fix + K/W + BG



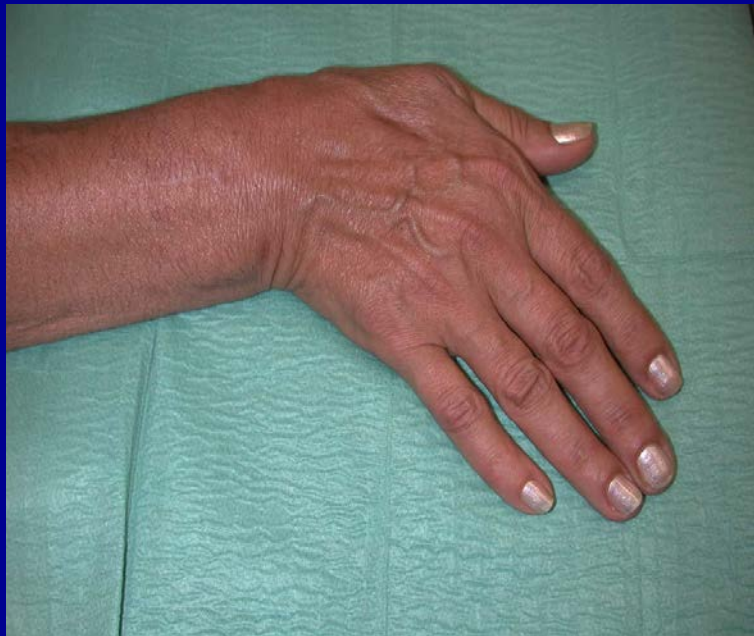

5 m



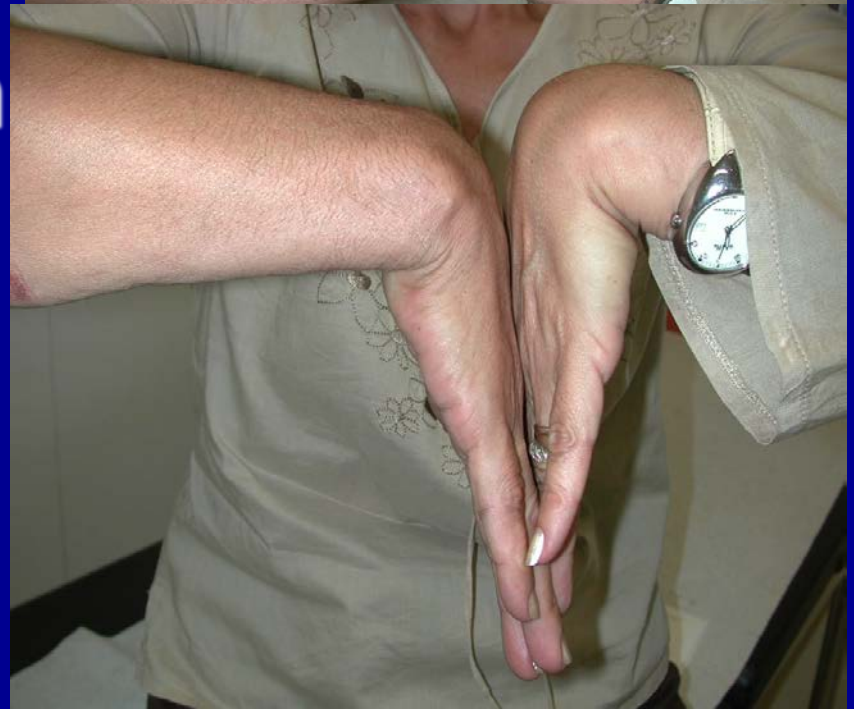

Case 4

Male pt-22 ys old

Fall from 4m height

Distal radius + scaphoid fracture

Treatment with

- ex-fix and K/W for distal radius
- headless screw for scaphoid



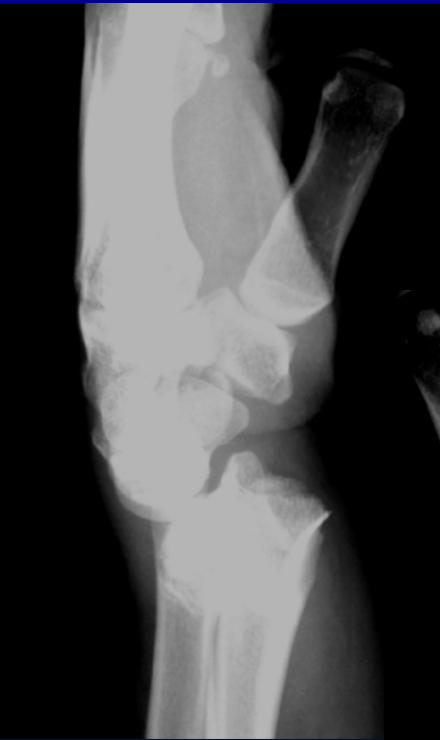

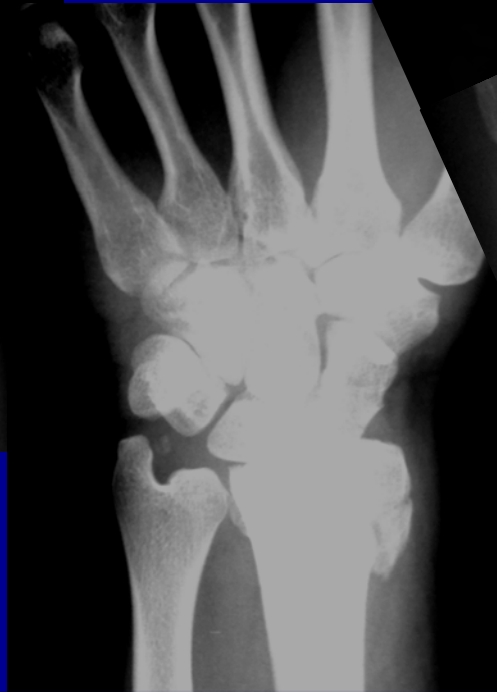

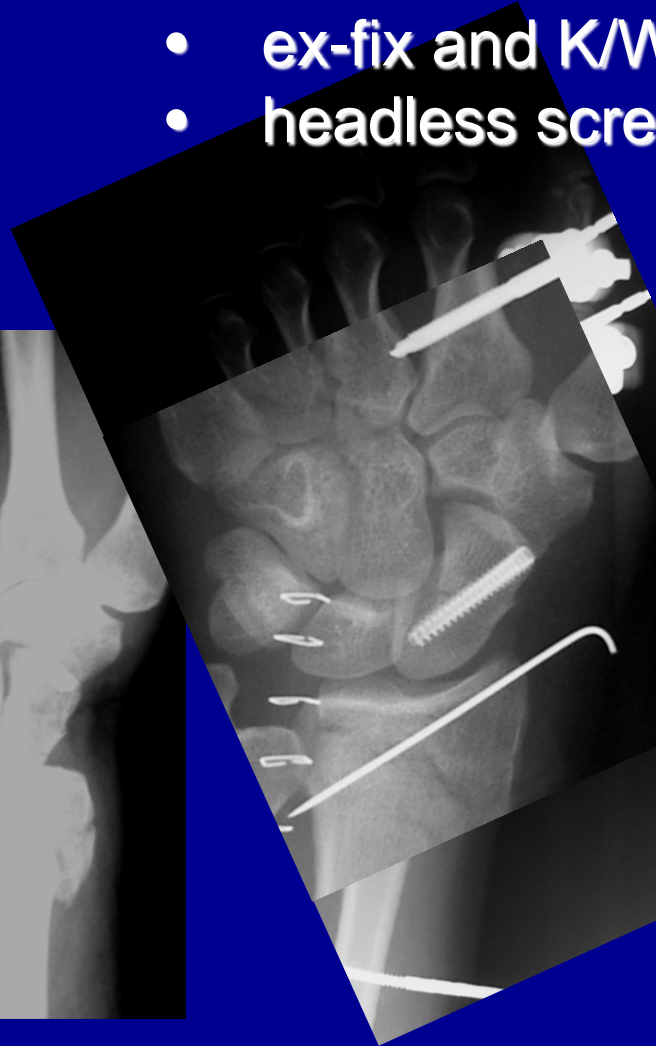

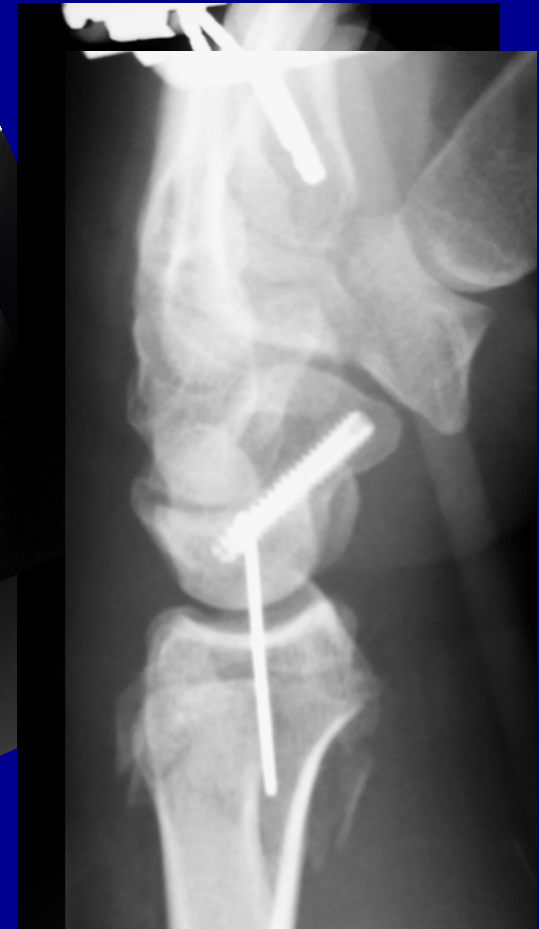

Fall from 4m height

Distal radius + scaphoid fracture

Treatment with

- ex-fix and K/W for distal radius
- headless screw for scaphoid

